

RARE PRESENTATION OF CENTRAL NERVOUS SYSTEM TUBERCULOSIS WITH BILATERAL ANTERIOR CEREBRAL ARTERY ANEURYSM: A CASE REPORT

Maryam Khalil¹, Mansoor Iqbal¹, Samer Naik¹, Ayma Khan¹, Zakir Jan¹, Mazhar Badshah¹

¹.Department of Neurology, Pakistan Institute of Medical Sciences, Islamabad, Pakistan

Maryam Khalil Department of Neurology, Pakistan Institute of Medical Sciences, Islamabad, Pakistan **Email:** maryamkhalil401@gmail.com

Date of submission: March 1, 2024 **Date of revision:** June 15, 2024 **Date of acceptance:** June 27, 2024

ABSTRACT

Central Nervous System tuberculosis (CNS TB) with intracranial aneurysms is rare and needs prompt diagnosis and early management. The presence of un-ruptured or ruptured aneurysms in the presence of CNS infection is difficult to treat in both acute settings and long-term management because of possible complications prevention. A female of 70 years of age presented with a history of fever, headache, vomiting, and altered sensorium for one week with GCS of 13/15, later developing paraparesis. She was diagnosed to have CNS tuberculosis with complicating bilateral anterior communicating artery (ACA) aneurysms. She was managed conservatively in our hospital and was referred for endovascular neurosurgical intervention for the aneurysms to another center because of non-availability in our setup. CNS infection with intracranial aneurysms is difficult to manage and such a combination of vascular complications of tuberculous meningitis must be kept in mind while dealing with such scenarios but carries a good prognosis if diagnosed and managed as early as possible to avoid complications.

KEYWORDS: CNS TB, Anterior communicating artery, Aneurysms

INTRODUCTION

With a global increase in tuberculosis incidence, prompt diagnosis and early treatment are needed. Especially in South Asian countries, the prevalence of this disease has a greater impact on the health care system. ¹Tuberculous meningitis is the most common but worst form of brain infection that needs long-term treatment with many complications. Complications include seizures, stroke, hydrocephalus, hearing loss, and psychiatric disturbances. Being a crippling disease, it has high morbidity and mortality. Untreated infection leads to disastrous complications of obstructive hydrocephalus and obliterative vasculitis.²⁻⁴

Stroke is the well-recognized complication of tuberculous meningitis but bilateral anterior cerebral infarction is rare.⁵ It can be due to anomalous cerebral vessels or space-occupying lesions. Its association with brain infection is rare but few cases were reported. Here we are presenting a case of a female of 70 years of age having a history of pulmonary tuberculosis diagnosed as having CNS tuberculosis with bilateral anterior cerebral artery aneurysm.

CASE PRESENTATION

A female of 70 years of age with a history of pulmonary tuberculosis 50 years back and hypertension presented in emergency with a one-week history of high-grade

fever, documented up to 101 degree F, intermittent associated with headache and vomiting, relieved by antipyretics. There was a history of dry cough on and off. Headache was occipital with moderate severity and was continuous, associated with nausea and vomiting, and was not relieved by analgesics. There was a neck pain that aggravated on movement. She developed altered sensorium in the last three days. There was a history of non-specific arthralgias and myalgias but no history of night sweats or weight loss.

On examination in emergency, her vital signs were blood pressure of 144/77 mmHg, pulse rate of 86 beats per minute, respiratory rate of 17 breaths/min and temperature of 100 degree F. Her random blood sugar levels were of 147 mg/dl. Glasgow Coma Scale (GCS) was 13 (E4V4M5). Pupils were bilaterally equal and reactive, the neck was supple, and no facial asymmetry was noted. Dilated funduscopy showed hypertensive retinopathy. She was moving all four limbs spontaneously and plantar reflex were bilaterally withdrawal. There were no signs of meningeal irritation. Chest examination showed a thoraco-abdominal type of respiration with bilateral harsh vesicular breathing. Cardiovascular and abdominal examinations were unremarkable.

On preliminary investigations, the blood complete picture, serum chemistry including liver function test,

renal function and serum electrolytes, and coagulation profile were done and were normal (Table 1).

Hepatitis B and C screening were negative. Plain computed tomography brain showed left frontal lobe

hypo-density. Anti-neutrophilic cytoplasmic antibody (ANA) was negative. The erythrocyte sedimentation rate (ESR) was 25mm/hr. Chest X-ray (CXR) showed bilateral infiltrates.

Table 1: Preliminary investigations

PARAMETERS	PATIENT LABS VALUES	NORMAL RANGE
1. BLOOD COMPLETE PICTURE		
WBC	8410/micro-litre	4000-10,000/microliter
HB	13 g/dl	12-15 g/dl
PLATELET COUNT	220,000/ micro-litre	140000-400000/microliter
2. SERUM CHEMISTRY		
LFTS	Bilirubin-0.27, ALT-33.4, ALP-106	Bilirubin-0.3-1.2mg/dl, ALT-4-42 U/L, ALP-35-105 U/L
RFTS	Urea-32.5, Cr-0.5	Urea -13-43mg/dl, Cr-0.5-1.1 mg/dl
Serum electrolytes	Na-136.6, K-3.49	Na-136-146mEq/L, K-3.5-5.1 mEq/L
3. COAGULATION PROFILE		
PT	11.81 sec	10-14 sec
APTT	28.97 sec	28-42 sec
INR	0.90	0-1.1
4. HEPATITIS B & C Screening	Negative	Negative
5. ANA	Negative	Negative
6. ESR	25mm/hr	Less than 30 mm/hr
7. HIV Screening	Negative	Negative

Specific investigations included cerebrospinal fluid studies (CSF) and they are mentioned in Table 2.

Table 2: CSF studies

CSF PARAMETERS	PATIENT'S VALUE	REFERENCE RANGE
CSF SAMPLE		
TLC (Lymphocyte, Neutrophil)	40/mm ³ (95%lympho,5%neutrophil)	Less than 5/mm ³
RBC	6000/mm ³	None
Xanthochromia	Present	Absent
Protein	38.2mg/dl	Less than 45 mg/dl
Glucose	67mg/dl (Serum glucose-130mg/dl)	40-70 mg/dl
Gene Xpert	MTB-detected very low	None
HSV I & II BY PCR	NEGATIVE	Negative
CSF Opening Pressure	20 cm of H ₂ O	10-25 cm of H ₂ O
CSF Cytology	Few bacteria seen, no malignant cells	None

Magnetic Resonance Imaging of the brain showed infarcts in the bilateral frontal region (parasagittal location) with no abnormal enhancement noted (Figure 1). Computed tomography angiography (CTA) showed aneurysmal dilatation of both anterior cerebral arteries with right ACA midline aneurysmal dilatation in midline measuring 3.9x4.7mm APXTR whereas left one measuring 3.6x4.2 mm APXTR (Figure 2). Computed tomography venography was normal.

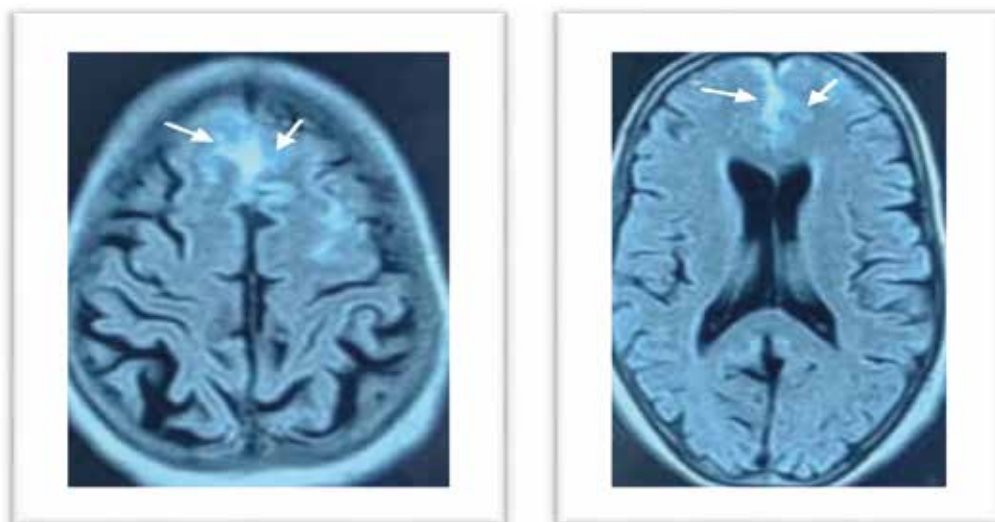

Figure 1: Magnetic Resonance Imaging of the brain showing infarcts in the bilateral frontal region

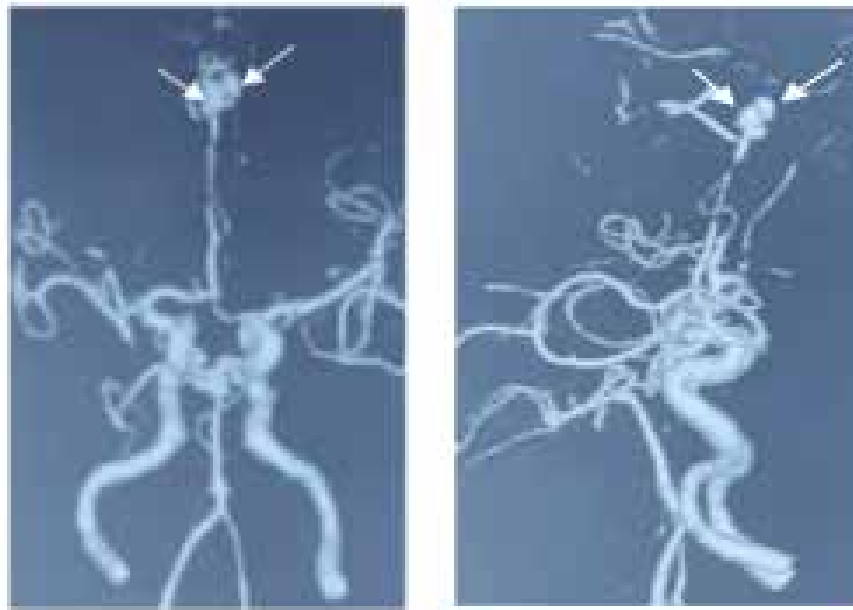

Figure 2: Computed tomography angiography (CTA) showing aneurysmal dilatation of both anterior cerebral arteries

Her treatment was started on the lines of subarachnoid hemorrhage (SAH). She was started on calcium channel antagonist to prevent vasospasm with good hydration and advice to avoid constipation through dietary modifications. Along with this, she was started on anti-tuberculous treatment (ATT) with oral steroids as per body weight. She improved clinically, and her GCS became 15/15. But she showed para-paresis with a power of 4/5 in both lower limbs. Neurosurgical consultation was sought and they advised an endovascular surgeon's opinion for any possible intervention. She was discharged on oral ATT with steroids along with a calcium channel antagonist. Pros/Cons/risks and prognosis were explained in detail along with advice of regular follow-up.

DISCUSSION

Being a catastrophic disease of the central nervous system, TBM may present as an acute infection or chronic infection with marked variability in presentation.⁶ Dysregulated inflammatory response results in secondary vasculitis and ultimately cerebrovascular accident.⁷ Our patient's diagnosis was compatible with probable TBM. She had altered mentation, focal neurologic signs, acute onset of illness, and an MTB detected on Gene X-pert, and the clinical improvement with anti-TBM treatment, was also supportive of TBM. Vascular complications of TBM include cerebral infarction and hydrocephalus. SAH is thought to be due to vasculitis or rupture of a mycotic aneurysm.^{8,9}

Several mechanisms may result in the formation of aneurysms, such as endovascular expansion beginning with the septic embolization from an infective origin resulting in the dissemination of tubercle bacilli into the arterial wall via the vasa-vasorum causing tuberculous embolic vasculopathy remote from primary tuberculous lesions. Secondly, there could be hematogenous spread with an autoimmune response to tuberculosis.¹⁰ Thirdly meningeal inflammatory exudate encroaches on the adventitia leading to enfeebling the vessel wall resulting in infective aneurysm formation.¹¹ Fourthly, the direct extension from a contiguous focus such as tuberculoma.⁴ Fifthly, pre-existing congenital or degenerative intracranial aneurysms can be ascertained coincidentally with tuberculous meningitis.

Infectious intracranial aneurysms arising from diverse primary infection foci, such as infective endocarditis, bacterial meningitis, or cavernous sinus thrombophlebitis were reported.¹⁰ One case was reported of bilateral ACA territory infarction in a patient with bacterial meningitis and miliary tuberculosis in 2019 in India.¹²

Few authors have reported such cases that showed extreme rarity of the combination of these conditions. In 1972, a female of 22 years of age reported having an anterior cerebral artery, middle cerebral artery, and posterior cerebral artery aneurysm.¹³ Similarly in 1981 and 1988 Whelan and Leiguarda reported MCA aneurysm.^{14,15} Cases were reported of MCA, posterior inferior cerebellar artery, and internal carotid artery

aneurysms with hemorrhages in TBM by Gupta, Griffiths, Tsuboi, and Jee-Hoon Roh respectively.¹⁶⁻¹⁹ Recently a case was reported in 2023 with a young male diagnosed with tubercular meningitis who developed third cranial nerve palsy during course of illness and was found to have aneurysm of left ICA-MCA junction.²⁰

CNS TB has a high mortality and morbidity. As it is rare and lacks data, the outcome of infectious intracranial aneurysms in TBM is uncertain and there is no widely accepted management or guidelines to follow in such scenarios. The management decision of an individual patient should probably include the location of aneurysms, surgical accessibility, number of lesions, and whether a bleed has occurred, with the latter carrying significant mortality. In such patients with or

without intracranial aneurysm, anti-tuberculous therapy should be initiated as quickly as possible. The anti-tuberculous therapy should be continued with successful treatment of aneurysms.²¹⁻²³ The limitation in our case was that endovascular neurosurgical intervention facilities and expertise are not available in our center so we have to refer the patient where such facilities are available.

CONCLUSION

CNS infection with intracranial aneurysms is difficult to manage and such a combination of vascular complications of tuberculous meningitis must be kept in mind while dealing with such scenarios. The prognosis is likely to be good if diagnosed and managed as early as possible to avoid complications.

REFERENCES

1. Jee- HR, Do Y N, Moon HP. A case of intracranial aneurysm and subarachnoid hemorrhage with tuberculous meningitis. *Neurol Asia*. 2011;16(2):157-61.
2. Brown RA. Polycystic disease of the kidneys and intracranial aneurysms. The etiology and interrelationship of these conditions: review of recent literature and report of seven cases in which both conditions coexisted. *Glasgow Med J*. 1951; 32:333-48.
3. Suwanwela C, Suwanwela N, Charuchinda S, Hongsaprabhas C. Intracranial mycotic aneurysms of extravascular origin. *J Neurosurgery*. 1972; 36:552-9.
4. Whelan MA, Stern J. Intracranial tuberculoma. *Radiology*. 1981; 138:75-81.
5. Bogousslavsky J, Regli F. Anterior cerebral artery territory infarction in the Lausanne Stroke Registry. Clinical and etiologic patterns. *Arch Neurol*. 1990;47:144-150.
6. *Emergency Med* 2003; 25:265-70. 16. Koh SB, Kim BJ, Park MH, Yu SW, Park KW, Lee DH. Clinical and laboratory characteristics of cerebral infarction in tuberculous meningitis: a comparative study. *J Clin Neurosci*. 2007; 14:1073-7.
7. Garg RK. Tuberculous meningitis. *Acta Neurol Scand*. 2010; 122:75-90.
8. Yeh ST, Lee WJ, Lin HJ, Chen CY, Te AL, Lin HJ. Nonaneurysmal subarachnoid hemorrhage secondary to tuberculous meningitis: report of two cases. *J Emergency Med*. 2003; 25:265-70.
9. Leonard JM, Des Prez RM. Tuberculous meningitis. *Infect Dis Clin North Am*. 1990; 4:769-87.
10. Lammie GA, Hewlett RH, Schoeman JF, Donald PR. Tuberculous cerebrovascular disease: a review. *J Infect*. 2009; 59:156-6
11. Leiguarda R, Berthier M, Starkstein S, Noguez M, Lylyk P. Ischemic infarction in 25 children with tuberculous meningitis. *Stroke*. 1988; 19:200-4
12. Muddasir AI, Sangram B. An Unusual Presentation of Cerebrovascular accident in the bilateral ACA territory with bacterial meningitis and miliary tuberculosis. *RGUHS J Med Sci*. April 2019; 9(2):85-88.
13. Suwanwela C, Suwanwela N, Charuchinda S, Hongsaprabhas C. Intracranial mycotic aneurysms of extravascular origin. *J Neurosurgery*. 1972; 36:552-9.
14. Whelan MA, Stern J. Intracranial tuberculoma. *Radiology* 1981; 138:75-81.
15. Leiguarda R, Berthier M, Starkstein S, Noguez M, Lylyk P. Ischemic infarction in 25 children with tuberculous meningitis. *Stroke*. 1988; 19:200-4
16. Gupta RK, Gupta S, Singh D, Sharma B, Kohli A, Gujral RB. MR imaging and angiography in tuberculous meningitis. *Neuroradiology*. 1994; 36:87-92.
17. Griffiths SJ, Sgouros S, James G, John P. Intraventricular haemorrhage due to ruptured posterior inferior cerebellar artery aneurysm in tuberculous meningitis. *Childs Nerv Syst*. 2000; 16:872-4.
18. Tsuboi M, Adachi H. [A ruptured distal aneurysm, thought to be a mycotic aneurysm, associated with acute subdural hematoma: case report and review of the literature]. *No shinkei geka*. 2002; 30:177-81.
19. Jee-Hoon Roh, Do Young Kwon, Moon Ho Park. A case of intracranial aneurysm and subarachnoid hemorrhage with tuberculous meningitis. *Neurology*

- Asia 2011; 16(2) : 157 – 161.
20. Biswas K, Das D, Sriram CV, Bhattacharya B, Biswas A, Chakraborty U. Intracranial Aneurysm in a case of Tubercular Meningoencephalitis, a Rare Presentation. *Neurology J.* 2023; 17(2).
 21. Gropper MR, Schulder M, Sharan AD, Cho ES. Central nervous system tuberculosis: medical management and surgical indications. *Surg Neurol*, 1995; 44:378-84
 22. World Health Organization. Treatment of tuberculosis: guideline for national programmes, 3rd ed. Geneva, Switzerland: World Health Organization, 2002. (Accessed on February 23, 2024)
 23. Blumberg HM, Burman WJ, Chaisson RE, Daley CL, Etkind SC, Friedman LN, et al. American Thoracic Society/Centers for Disease Control and Prevention/Infectious Diseases Society of America: treatment of tuberculosis. *Am J Respir Crit Care Med.* 2003;167(4):603-62.

Conflict of interest: Author declares no conflict of interest.

Funding disclosure: Nil

Authors' contribution:

Maryam Khalil; concept, case management, data collection, data analysis, manuscript writing

Mansoor Iqbal; concept, case management, data collection, data analysis, manuscript writing

Samer Naik; case management, data collection, data analysis, manuscript writing

Ayma Khan; data collection, data analysis, manuscript review

Zakir Jan; case management, data analysis, manuscript review

Mazhar Badshah; case management, data analysis, manuscript review

All the authors have approved the final version of the article and agree to be accountable for all aspects of the work.



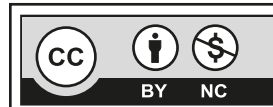

This is an Open Access article distributed under the terms of the Creative Commons Attribution-Non Commercial 2.0 Generic License.